

Persistent Extraradicular Infection in Root-filled Asymptomatic Human Tooth: Scanning Electron Microscopic Analysis and Microbial Investigation after Apical Microsurgery

Fernanda G.C. Signoretti, DDS, MSc,* Marcos S. Endo, DDS, MSc,*
Brenda P.F.A. Gomes, DDS, MSc, PhD,* Francisco Montagner, DDS, MSc, PhD,[†]
Fernanda B. Tosello, DDS,* and Rogério C. Jacinto, PhD*[‡]

Abstract

Introduction: Procedural accidents have a negative effect on healing and might contribute to the persistence of infections in inaccessible apical areas, requiring surgical intervention. This report describes a case of persistent apical periodontitis of a lower left first molar associated with the sinus tract and a periapical lesion that required nonsurgical endodontic retreatment and apical surgery for resolution. **Methods:** The tooth had received endodontic treatment 3 years ago and had to be retreated using the crown-down technique with chemical auxiliary substance (2% chlorhexidine gel), foramen patency, and enlargement and was filled in a single appointment. The occlusal access cavity was immediately restored with composite resin. After 1 month, it could be observed that the sinus tract persisted and, radiographically, the lesion remained unaltered. Therefore, endodontic microsurgery was indicated. Apical microsurgery was performed under magnification with the use of a dental operating microscope including apicectomy, root end with ultrasound, and sealing with mineral trioxide aggregate. A microbiological sample was collected from the apical lesion. The resected distal root apex was observed by scanning electron microscopy. **Results:** The following species were detected: *Actinomyces naeslundii* and *Actinomyces meyeri*, *Propionibacterium propionicum*, *Clostridium botulinum*, *Parvimonas micra*, and *Bacteroides ureolyticus*; scanning electron microscopic analysis revealed bacterial biofilm surrounding the apical foramen and external radicular surface. Gutta-percha overfilling at the apex because of a zip caused during initial endodontic treatment could be observed. A 6-month follow-up showed apparent

radiographic periapical healing, which progressed after 24 months. **Conclusion:** Gram-positive anaerobic bacteria and extraradicular biofilm seem to participate in the maintenance of persistent periapical pathology, and endodontic retreatment followed by periapical microsurgery proved to be a successful alternative in the resolution of persistent extraradicular infections. (*J Endod* 2011;37:1696–1700)

Key Words

Apical periodontitis, apical surgery, endodontic failure, endodontic outcome, nonsurgical retreatment, root canal infection

The failure of nonsurgical root canal treatment is commonly related to the presence of residual bacteria (persistent infection) or the reinfection of a previously disinfected root canal environment (secondary infection) (1). Unsuccessful outcomes can be attributed to persistent intraradicular infections found in previously uninstrumented canals, dentinal tubules, or the complex irregularities of the root canal system (2–4). The extraradicular causes of endodontic failures include periapical actinomycosis (5), a foreign-body reaction caused by extruded endodontic materials (6), the accumulation of endogenous cholesterol crystals in the apical tissues (7), and an unresolved cystic lesion (8). Formerly treated teeth with persistent periapical lesions might be preserved with nonsurgical retreatment, assuming the tooth is restorable and periodontally sound. Previous procedural accidents have a negative effect on healing (9). Besides, they might contribute to the establishment of infections at inaccessible apical areas, requiring a surgical intervention (10).

Periradicular surgery is indicated in cases of unsuccessful outcomes after primary root canal therapy followed by nonsurgical retreatment. The goal of periradicular surgery is the removal of diseased periapical tissues and the sealing of the apical root canal system to facilitate the regeneration of hard and soft tissues, including the formation of new attachment cells (11).

This clinical article reports a case of persistent apical periodontitis on the lower left first molar associated with a sinus tract, which was treated with nonsurgical endodontic retreatment and surgical procedures. This case report shows the limitations imposed by inadequate clinical procedures such as transportation and ledging of the main canals to achieve an adequate disinfection during first root canal treatment.

From the *Department of Restorative Dentistry, Endodontic Area, Piracicaba Dental School, State University of Campinas, Campinas, Brazil; [†]Department of Conservative Dentistry, Federal University of Rio Grande do Sul, Porto Alegre, Rio Grande do Sul, Brazil; and [‡]Endodontic Division, Pelotas Dental School, Federal University of Pelotas, Pelotas, Brazil.

Address requests for reprints to Dr Rogério C. Jacinto, Faculdade de Odontologia de Pelotas, FOP-UFPEL, Rua Gonçalves Chaves 457, Pelotas, RS, Brazil, CEP: 96015-560. E-mail address: rogeriocastilho@hotmail.com
0099-2399/\$ - see front matter

Copyright © 2011 American Association of Endodontists.
doi:10.1016/j.joen.2011.09.018

Case Report

A 38-year-old female patient was referred to the Endodontic Department of the University of Campinas complaining about a persistent sinus tract on the buccal alveolar mucosa associated with the distal apex of the lower left first molar. The patient did not report the presence of spontaneous pain. Periapical pathology could be observed in the preoperative radiograph. The dental history indicated that the lower left first molar had previously received root canal treatment 3 years ago. The patient's medical history was noncontributory. There was no history of drug allergies. Radiographic examination showed an apparent radiolucency around the distal apex and widening of the periodontal ligament at the apex of the mesial root (Fig. 1A). The quality of the root canal filling was inadequate because, radiographically, the limit of the filling was below the standard required with a possible deviation in the apical third of the mesial and distal canals. Clinical examination showed a negative response to percussion and palpation tests. Periodontal examination revealed probing depths of 3 mm or less without mobility. The tooth had been restored with amalgam. Based on the history, clinical tests, and radiographs, a diagnosis of a root-filled tooth with persistent periapical periodontitis was established.

The patient was informed that conventional root canal retreatment and follow-up was the initial approach to reach infection control and apical healing. However, the persistence of the sinus tract and clinical symptoms would lead to apical endodontic surgery as a complementary approach to the resolution of the pathology. The patient consented to the treatment plan.

Nonsurgical Endodontic Retreatment

After local anesthesia (2% lidocaine with 1:100,000 epinephrine), a rubber dam was placed, and the tooth and surrounding field were disinfected with 30% hydrogen peroxide followed by a 2.5% sodium hypochlorite solution for 30 seconds each. The coronal restoration and root canal filling materials were removed. Close inspection under high magnification with the dental operating microscope (D F Vasconcellos S/A, São Paulo, Brazil) showed an untreated distolingual canal. The root canal filling material was removed with Gates-Glidden drills in the coronal two thirds and K-files in the apical third. A further root canal retreatment was performed using the crown-down technique with 2% chlorhexidine gel as an auxiliary chemical substance followed by irrigation with a sterile physiological solution, patency, and foramen enlargement for appropriate cleaning of this area (ie, mesiobuccal, mesiolingual, and distolingual). Apical patency could not be accomplished in the distobuccal canal because of ledging. The working length was established with an apex locator (Novapex; Forum Technologies, Rishon le-Zion, Israel). The first file that bound at the working length was #25 K-file (mesiobuccal), #25 K-file (mesiolingual), #30 K-file (distobuccal), and #30 K-file (distolingual). Three additional manual K-files (Dentsply Maillefer, Ballaigues, Switzerland) were used after the first instrument that fitted the working length. Therefore, the final file used for apical preparation at the working length was #40 K-file (mesiobuccal), #40 K-file (mesiolingual), #45 K-file (distobuccal), and #45 K-file (distolingual). A solution of 17% EDTA was used for 3 minutes to remove the smear layer. The canals were dried with sterile paper points and then filled with gutta-percha and Endomethasone sealer (Septodont, Saint-Maur-des-Fossés, France) using a warm vertical combined with a lateral condensation technique. After endodontic retreatment, the tooth was restored with composite resin (Filtek Z250; 3M ESPE, St Paul, MN), which was clinically adequate. Figure 1B shows a postoperative radiograph after nonsurgical retreatment. After 1 month, it could be observed that the sinus tract persisted

and the patient reported the persistence of discomfort upon vertical percussion. The endodontic microsurgery was indicated.

Periradicular Microsurgery and Sampling Procedures

Immediately before surgery, the gingival and mucosa were washed with 0.2% chlorhexidine gluconate for disinfection followed by a local rinse with 5% Tween 80 and 0.07% soy lecithin (to reduce the carryover effect of chlorhexidine). After local anesthesia with 2% lidocaine with 1:100,000 epinephrine for the left mandibular nerve block and buccal infiltration, a mucoperiosteal flap was made. Periapical pathology was noted at the apex of the distal root with cortical bone fenestration. The periapical tissues were removed with a sterile curette, and a microbial sample was obtained by rubbing sterile paper points against the root apex, which was held in place for 60 seconds inside the surgical cavity. The paper points were pooled in a sterile tube containing 1 mL of VMGA III (12) transport medium for microbial cultivation. The sterility of the operative field was checked by collecting a periosteal tissue sample from an area adjacent to the surgical site using curettes and paper points to test for bacterial contamination.

The granulation tissue was excised, and osteotomy was performed. Three millimeters of the distal root apex was resected orthogonally to their longitudinal axis (Fig. 1C) using a tungsten-carbide straight fissure drill (Maillefer Zekrya; Dentsply-Maillefer Instruments, Ballaigues, Switzerland) under constant 0.9% sodium chloride solution irrigation with the aid of a surgical operating microscope and micromirror. The root tip was then removed with sterile tweezers, rinsed in sterile saline, and placed in 0.2% trypsin solution for 24 hours for later scanning electron microscopic (SEM) analysis.

The resected root surfaces were examined at high magnification ($\times 12$). The root-end cavity was prepared with microsurgical ultrasonic tips (Pro Ultra Surgical Tips; Dentsply, Tulsa, OK) and subsequently filled with mineral trioxide aggregate (MTA) (ProRoot; Dentsply). Flap closure was obtained with 5-0 nylon sutures. Postoperative radiographs were taken. The patient received postoperative instructions. Additional antibiotics and analgesics were provided to the patient (amoxicillin 500 mg, 3 times a day for 5 days, and ibuprofen 600 mg for pain, 2 times a day as needed). The patient returned 1 week later for suture removal and reported slight postoperative pain. Healing of the surgery was uneventful. The patient was examined clinically and radiographically at the 6- and 24-month recall visits. The tooth was asymptomatic. Periapical healing around the apical root area could be observed in the follow-up radiographies (Fig. 1D).

Microbiological Identification

The isolation and identification of the microorganisms were performed by the use of culture techniques for phenotypic characterization as described previously (13). In summary, inside an anaerobic chamber, the samples were vortexed for 60 seconds and diluted in fastidious anaerobe broth (Lab M, Bury, UK) by 10-fold serial dilution to 10^{-4} . A volume of 50 μ L of each dilution was spread onto 5% defibrinated sheep blood (Fastidious Anaerobe Agar [FAA], Lab M) containing 5 mg/mL of hemin (final concentration of 5 μ g/mL) and 1 mg/mL of vitamin K1 (final concentration of 1 μ g/mL). Selective culture media were also used as follows: 5% sheep blood FAA + NAL (0.001% w/v nalidixic acid) + vancomycin (0.5 mg/L) to select gram-negative anaerobic bacteria, 5% sheep blood FAA + kanamycin + vancomycin to select "black-pigmented bacteria," 5% sheep blood FAA + neomycin (0.0075% w/v neomycin) for clostridia and other anaerobes, and 5% sheep blood FAA + nalidixic acid (0.001% w/v nalidixic acid) for gram-positive anaerobes and *Actinomyces* involved. The plates were incubated at 37°C in an anaerobic atmosphere for up to

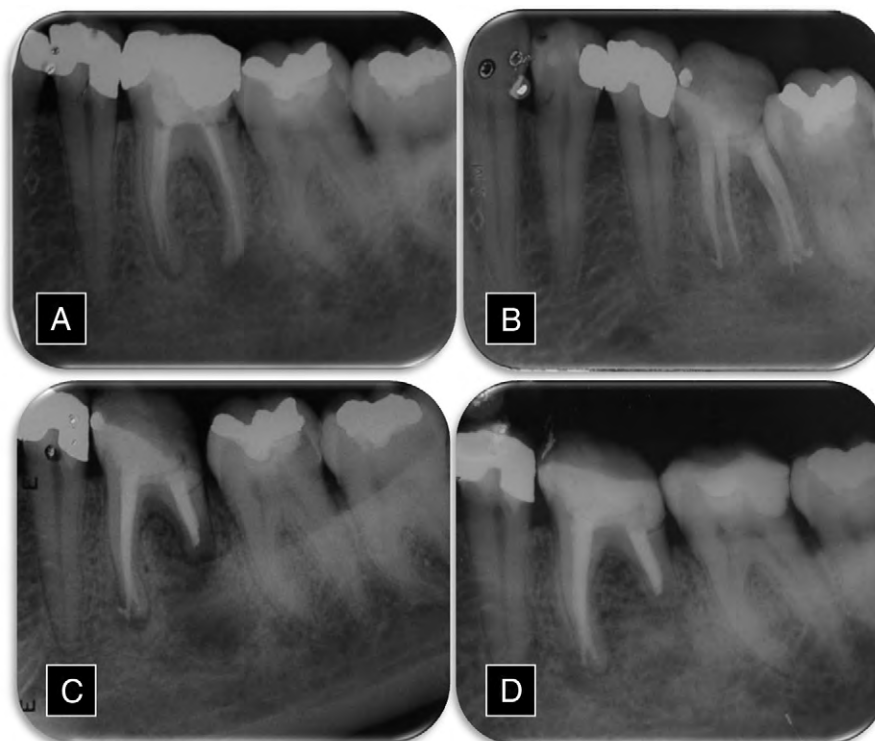

Figure 1. (A) A preoperative periapical radiograph showing tooth #36 with an apparent radiolucency around the distal apex and widening of the periodontal ligament at the apex of the mesial root. (B) A postoperative radiograph after nonsurgical retreatment. (C) An immediate postoperative radiograph showing the resected distal root. (D) The 24-month radiograph follow-up showing apical healing.

14 days. The same dilutions were plated in 5% sheep blood brain-heart infusion agar (Oxoid, Basingstoke, UK) and incubated aerobically at 37°C. All aerobic cultures were examined after 24 to 48 hours, whereas anaerobic cultures were kept for at least 2 weeks but examined for growth every 3 days. Preliminary characterization of microbial species was based on their growth in the anaerobic chamber; in the aerobic incubator; and also in 5% CO₂ incubator (IG 150 CO₂ incubator; Jouan SA, Saint-Herblain, France), colonial pigmentation and morphology, Gram stain, and catalase production. Biochemical tests were used for the speciation of individual isolates as follows: Rapid ID 32 A (BioMérieux SA, Marcy-l'Étoile, France) for strict anaerobic rods; API Staph (BioMérieux SA) for staphylococci and micrococci; Rapid ID 32 Strep (BioMérieux SA) for streptococci; and Rapid ID NH System (Innovative Diagnostic Systems Inc, Atlanta, GA) for *Eikenella*, *Haemophilus*, *Neisseria*, and *Actinobacillus*; and API C Aux (BioMérieux SA) for yeasts. Miniapi software (BioMérieux SA) was used to read ID 32 tests automatically and visually read API range tests (BioMérieux).

SEM Procedure

The root fragment removed during periradicular surgery was immediately immersed in 0.2% trypsin solution for periodontal fiber dissolution over a period of 24 hours. The apex was fixed in Karnovsky solution (2.5 glutaraldehyde, 4.0% paraformaldehyde, and 0.1 mol/L sodium cacodylate; pH = 7.02-7.4) for 1 week. The specimen was then dehydrated in an ethanol series, dehydrated in a critical point device (Denton Vacuum DCP-1; Denton Vacuum, Moorestown, NJ), and gold sputter coated (Denton Vacuum Desk II; Denton Vacuum). The surface of the root tip was then studied under a scanning electron microscope operated at 15 kV (Jeol JSM-5600 LV, Akishima, Tokyo, Japan). Magnifications were performed to analyze the root apex with gutta-percha extruded from the initial treatment ($\times 25$) (Fig. 2),

external radicular surface ($\times 100$ and $\times 400$), uninstrumented apical foramen ($\times 200$) (Fig. 3A), and colonies adhering to irregularities ($\times 1,500$ and $\times 3,300$) (Fig. 3B and C).

Results

In the present clinical case, the association of nonsurgical and surgical procedures resulted in tooth survival in a 2-year follow-up. The preoperative periapical radiograph shows the lower left first molar with an apparent radiolucency around the distal apex and a widening of the periodontal ligament at the apex of the mesial root (Fig. 1A). A postoperative radiograph after nonsurgical retreatment and an immediate postoperative radiograph showing the resected distal root can be seen in Figures 1B and C. After 24 months, the follow-up radiograph showed apical healing.

The resected distal root apex of the failed endodontically retreated lower left first molar was observed by scanning electron microscopy, which revealed bacterial biofilm surrounding the apical foramen and external radicular surface. The SEM image shows both gutta-percha overfilling extruding through a zip caused during endodontic initial treatment as well as the location of the original foramen. Extruded gutta-percha observed in the root apex was not removed after endodontic retreatment (Fig. 2).

This clinical report identified the microorganisms that should be associated with the persistence of the infection. The sample from the resected root apex surface and periapical lesion contained *Actinomyces naeslundii*, *Actinomyces meyeri*, *Propionibacterium propionicum*, *Clostridium botulinum*, *Parvimonas micra*, and *Bacteroides ureolyticus*.

Discussion

The management of post-treatment apical pathology includes nonsurgical retreatment, apical surgery, or extraction and immediate

Figure 2. A scanning electron micrograph of extruded gutta-percha observed in the root apex was not removed after endodontic retreatment (magnification $\times 25$). (A) The filling material after nonsurgical root canal retreatment. (B) Previous root canal filling material that extruded through apical ledging during deobturation.

implant placement. Nonsurgical retreatment of persistent apical periodontitis is the first choice for treatment because it is less invasive (14, 15). In the present clinical case, nonsurgical retreatment was indicated because of the radiographic appearance of insufficient root canal therapy. Furthermore, there was radiographic evidence of a periapical lesion with the presence of defective root filling, the presence of sinus tract, and coronal microleakage. Resorption lacunae at the root apex surface could be observed in the SEM image, which could have been formed in response to the bacterial byproducts.

Clinicians are often misled by the belief that procedural errors, such as broken instruments, perforations, overfilling, underfilling, ledges, and root canal therapies with iatrogenically altered root canal morphology, can be the direct cause of endodontic failure (14). However, all cases with remaining viable bacteria in the root canal system are at constant risk of periradicular inflammation persistence. Culture and microscopic studies have reported the occurrence of extraradicular infections in both treated and untreated root canals (5).

Actinomyces species have previously been found in association with unhealed periapical lesions (3). They have been reported to occur in persistent and secondary intraradicular infections, and they may be a cause of extraradicular infection, especially in clinical situations associated with periapical actinomycosis.

Microorganisms in biofilm structures show higher resistance to antimicrobial agents and host defense mechanism than planktonic cells (16). Apical periodontitis has been referred to as an intraradicular biofilm-induced chronic disease (17). *P. propionicum* has been isolated from 2%-8% of the root canal treated teeth (18), although a molecular study identified *P. propionicum* in more than one half of the samples (19). *Actinomyces* species and *P. propionicum* have been reported to be involved in extraradicular infections because they possess the ability to survive in the apical tissues (20).

Further knowledge of the local and systemic biological consequences of residual post-treatment root infection and post-treatment apical periodontitis must be acquired (10). Recently, long-standing inflammation has been related to the risk of cardiovascular diseases. In a study in which plasma C-reactive protein (CRP), a marker for systemic inflammation, was measured in 1,068 male adults, half of the cases developed coronary heart disease (CHD) over the course of a 14-year study. It was found that those with very low levels of CRP, <0.5 mg/L, rarely contracted CHD; however, when CRP was higher than 1.0 mg/L, the risk of CHD was increased (21). Further studies are required to determine if long-standing apical periodontitis of endodontic origin also elevates systemic levels of CRP in humans (22).

The clinical success of an endodontic retreatment seems to be related to the management of the alterations in the natural course of the root canals caused by previous root canal treatment (9). Among the strategies to clean the most apical portion of the main canal are to prepare the root canals of the apical foramen (23) and to use a patency file and foramen enlargement associated with a biocompatible auxiliary chemical substance (2% chlorhexidine gel). This clinical case was accomplished in a single appointment. Other studies have used intracanal medication (24). However, Ricucci and Siqueira (24) reported a persistence of bacteria in the apical root canal and within dentinal tubules even after a 75-day period of intracanal calcium hydroxide placement, which could have led to failure of endodontic the treatment.

Observation of a large patient population during a 5-year period revealed a high survival rate of teeth after endodontic retreatment performed by endodontists regardless of the etiology, specific treatment

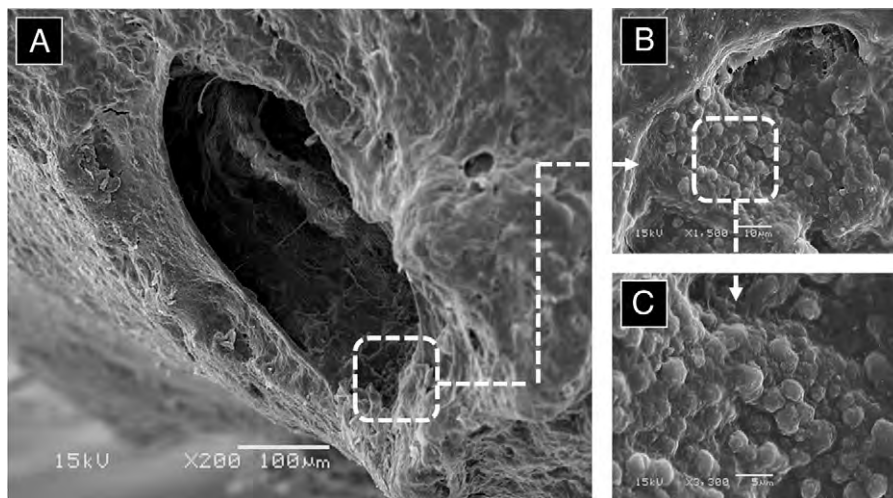

Figure 3. (A) Uninstrumented apical foramen ($\times 200$). (B and C) Bacterial colonies adhering to external radicular surface ($\times 1,500$ and $\times 3,300$).

technique, tooth group, or special patient characteristics. Of the teeth extracted after retreatment, molars proved to be the predominant group (12.2%) (15), which might be explained by an increase in the level of complexity of retreatment procedures associated with posterior teeth.

The introduction of microsurgical techniques in endodontics considerably improved the success rate of the treatment (25). In the present clinical case, the association of nonsurgical and surgical procedures resulted in tooth survival in a 2-year follow-up. Nonsurgical retreatment before or in conjunction with endodontic surgery has shown 1% to 25% higher success rates than endodontic surgery without prior nonsurgical retreatment (26).

During surgery, the apical canals, exposed isthmuses, and accessory canals (27) must be carefully located with the aid of a dental operating microscope and micromirror (28) and then irrigated ultrasonically to remove bacteria, debris, and smear layer (29) before filling. A root tip must be resected perpendicular to the long axis of the root to reduce the number of exposed dentinal tubules (30). Three millimeters of the apical root tissues was resected to eliminate the majority of apical ramifications and lateral canals (30). The use of magnification during endodontic procedures enhances the view of the operating field; provides better control of instruments and placement of dental materials; and allows for an improved detection and management of obstructions, anatomic variations, or fractures (31). Studies that have used the operating microscope have shown high rates of success for endodontic surgeries (32) and nonsurgical retreatment (33). MTA has been recommended for root-end filling in apical surgery regardless of the type of treated tooth (34).

Many practitioners consider the single-tooth implant as a reasonable alternative for the preservation of the natural dentition. However, if a tooth is deemed restorable from a restorative and periodontal aspect, endodontic therapy should be the first treatment option considered, as observed in this present case. It is important to highlight that the 2 treatment alternatives have different aims; endodontic treatment is provided to treat or prevent apical periodontitis, whereas implants are used to replace missing teeth (35).

In conclusion, gram-positive anaerobic bacteria and extraradicular biofilm seem to participate in the maintenance of persistent periapical pathology, and endodontic retreatment followed by periapical microsurgery proved to be a successful alternative in the resolution of persistent extraradicular infections.

Acknowledgments

The authors deny any conflicts of interest related to this study.

References

1. Siqueira JF Jr. Reaction of periradicular tissues to root canal treatment: benefits and drawbacks. *Endod Topics* 2005;10:123–47.
2. Stropko JJ. Canal morphology of maxillary molars: clinical observations of canal configurations. *J Endod* 1999;25:446–50.
3. Nair PN. On the causes of persistent apical periodontitis: a review. *Int Endod J* 2006;39:249–81.
4. Ricucci D, Siqueira JF Jr. Anatomic and microbiologic challenges to achieving success with endodontic treatment: a case report. *J Endod* 2008;34:1249–54.
5. Tronstad L, Barnett F, Cervone F. Periapical bacterial plaque in teeth refractory to endodontic treatment. *Endod Dent Traumatol* 1990;6:73–7.
6. Nair PN, Sjögren U, Krey G, Sundqvist G. Therapy-resistant foreign body giant cell granuloma at the periapex of a root-filled human tooth. *J Endod* 1990;16:589–95.
7. Nair PN. Cholesterol as an aetiological agent in endodontic failures: a review. *Aust Endod J* 1999;25:19–26.
8. Nair PN, Pajarola G, Schroeder HE. Types and incidence of human periapical lesions obtained with extracted teeth. *Oral Surg Oral Med Oral Pathol Oral Radiol Endod* 1996;81:93–102.
9. Gorni FG, Gagliani MM. The outcome of endodontic retreatment: a 2-yr follow-up. *J Endod* 2004;30:1–4.
10. Wu MK, Dummer PM, Wesselink PR. Consequences of and strategies to deal with residual post-treatment root canal infection. *Int Endod J* 2006;39:343–56.
11. von Arx T, Gerber C, Hardt N. Periradicular surgery of molars: a prospective clinical study with a one-year follow-up. *Int Endod J* 2001;34:520–5.
12. Möller AJ. Microbiological examination of root canals and periapical tissues of human teeth. *Methodological studies. Odontol Tidskr* 1966;74:1–380.
13. Jacinto RC, Montagner F, Signoretto FG, Almeida GC, Gomes BP. Frequency, microbial interactions, and antimicrobial susceptibility of *Fusobacterium nucleatum* and *Fusobacterium necrophorum* isolated from primary endodontic infections. *J Endod* 2008;34:1451–6.
14. Siqueira JF Jr. Aetiology of root canal treatment failure: why well-treated teeth can fail. *Int Endod J* 2001;34:1–10.
15. Salehrabi R, Rotstein I. Epidemiologic evaluation of the outcomes of orthograde endodontic retreatment. *J Endod* 2010;36:790–2.
16. Costerton JW, Lewandowski Z, Debeer D, Caldwell D, Korber D, James G. Biofilms: the customized microniche. *J Bacteriol* 1994;176:2137–42.
17. Nair PN, Henry S, Cano V, Vera J. Microbial status of apical root canal system of human mandibular first molars with primary apical periodontitis after “one-visit” endodontic treatment. *Oral Surg Oral Med Oral Pathol Oral Radiol Endod* 2005;99:231–52.
18. Sundqvist G, Figdor D, Persson S, Sjögren U. Microbiologic analysis of teeth with failed endodontic treatment and the outcome of conservative re-treatment. *Oral Surg Oral Med Oral Pathol Oral Radiol Endod* 1998;85:86–93.
19. Siqueira JF Jr, Rôças IN. Polymerase chain reaction detection of *Propionibacterium propionicus* and *Actinomyces radidentis* in primary and persistent endodontic infections. *Oral Surg Oral Med Oral Pathol Oral Radiol Endod* 2003;96:215–22.
20. Sunde PT, Olsen I, Debelian GJ, Tronstad L. Microbiota of periapical lesions refractory to endodontic therapy. *J Endod* 2002;28:304–10.
21. Ridker PM, Cushman M, Stampfer MJ, Tracy RP, Hennekens CH. Inflammation, aspirin, and the risk of cardiovascular disease in apparently healthy men. *N Engl J Med* 1997;336:973–9.
22. Marton IJ, Kiss C. Influence of surgical treatment of periapical lesions on serum and blood levels of inflammatory mediators. *Int Endod J* 1992;25:229–33.
23. Buchanan IS. The standardized-taper root canal preparation—part 1. Concepts for variably tapered shaping instruments. *Int Endod J* 2000;33:516–29.
24. Ricucci D, Siqueira JF Jr. Apical actinomycosis as a continuum of intraradicular and extraradicular infection: case report and critical review on its involvement with treatment failure. *J Endod* 2008;34:1124–9.
25. Karabucak B, Setzer FC. Conventional and surgical retreatment of complex periradicular lesions with periodontal involvement. *J Endod* 2009;35:1310–5.
26. Wang N, Knight K, Dao T, Friedman S. Treatment outcome in endodontics: the Toronto Study—phases I and II: apical surgery. *J Endod* 2004;30:751–61.
27. von Arx T. Frequency and type of canal isthmuses in first molars detected by endoscopic inspection during periradicular surgery. *Int Endod J* 2005;38:160–8.
28. Rubinstein RA, Kim S. Short-term observation of the results of endodontic surgery with the use of a surgical operation microscope and super-EBA as root-end filling material. *J Endod* 1999;25:43–8.
29. Lee SJ, Wu MK, Wesselink PR. The effectiveness of syringe irrigation and ultrasonics to remove debris from simulated irregularities within prepared root canal walls. *Int Endod J* 2004;37:672–8.
30. Kim S, Kratchman S. Modern endodontic surgery concepts and practice: a review. *J Endod* 2006;32:601–23.
31. Carr GB. Microscopes in endodontics. *J Calif Dent Assoc* 1992;20:55–61.
32. Taschieri S, Del Fabbro M, Testori T, Francetti L, Weinstein R. Endodontic surgery using 2 different magnification devices: preliminary results of a randomized controlled study. *J Oral Maxillofac Surg* 2006;64:235–42.
33. De Cheigny C, Dao TT, Basrani BR, et al. Treatment outcome in endodontics: the Toronto study—phases 3 and 4: orthograde retreatment. *J Endod* 2008;34:131–7.
34. von Arx T, Hänni S, Jensen SS. Clinical results with two different methods of root-end preparation and filling in apical surgery: mineral trioxide aggregate and adhesive resin composite. *J Endod* 2010;36:1122–9.
35. Morris MF, Kirkpatrick TC, Rutledge RE, Schindler WG. Comparison of nonsurgical root canal treatment and single-tooth implants. *J Endod* 2009;35:1325–30.